

Epidermoid Cyst in an Unusual Location: A Case Report

Gustavo Bustamante, Alejandro Cedeño, Ligia Perez, Enmanuel Parra*, Claudia Angulo

Department of Oral Surgery, School of Dentistry, Universidad del Zulia, Venezuela

ARTICLE INFO

Article history:

Received 24 March 2020

Received in revised form 16 June 2020

Accepted 04 July 2020

Available online 11 July 2020

Keywords:

Mouth Mucosa

Epidermal cyst

Follicular cyst

Oral cavity

ABSTRACT

Epidermoid cysts account for approximately 80% of follicular skin cysts. They are considered a benign condition that can occur anywhere in the body; in the microscopic examination, this cyst reveals a cavity lined by stratified squamous epithelium resembling an epidermis, a lumen filled with degenerating orthokeratin. It is sporadic in the oral cavity, representing only 1.6% of all cysts. Its appearance in the buccal mucosa has been poorly reported. The purpose of this article is to describe a case of a 22-year-old male with an epidermoid cyst in this unusual location. This entity should not be ruled out of lesions that may occur in the oral cavity, even when its incidence is extremely low.

1. Introduction

Epidermoid cysts (EC) account for approximately 80% of follicular skin cysts and are considered benign conditions that can occur anywhere in the body.^[1] EC can arise at any age, but it is more frequent adulthood; it is more predominantly found in males. The face, neck, periauricular area, and upper trunk are more commonly involved. EC are fluid-filled protrusions originating from the follicular infundibulum and lying just under the surface of the skin. Lesions usually occur spontaneously; however, implantation of the epithelium resulting from trauma is considered an etiologic factor.^[2] Rarely, such epidermal inclusion can develop in the mouth.^[3] It may result in a complicated, correct diagnosis of these lesions in the oral cavity due to its unusual presentation. To achieve a proper diagnosis and develop a correct surgical strategy, specialized imaging examinations such as ultrasonography, computed tomography, magnetic resonance imaging, and histopathological examination, should be carried out.^[1] In a microscopic examination, this cyst reveals a cavity lined by stratified squamous epithelium resembling an epidermis, with the lumen filled with degenerating orthokeratin.^[3] The purpose of this article is to describe a rare case of an epidermoid cyst in the right buccal mucosa of a 22-year-old male as well as a review of the literature.

2. Case presentation

A 22-year-old male patient attended our service, presenting a painless tumefaction in the right facial region with an undefined time of evolution. His medical record was unremarkable. A nodular lesion in the proper oral mucosa, firm, well-circumscribed, and painless on palpation was evidenced on clinical

examination. An isodense, encapsulated, well-circumscribed unilocular lesion was observed in the right lateral buccal mucosa on the CT scan. Among the differential diagnoses, lipoma and a salivary gland tumor were managed, so it was decided to perform excisional biopsy intraorally under local anesthesia. The cystic lesion was enucleated using a vertical incision at the right buccal mucosa surface, obtaining a 1.5 x 1.4cm sample of brownish coloration with an irregular surface and texture (Figure. 1).



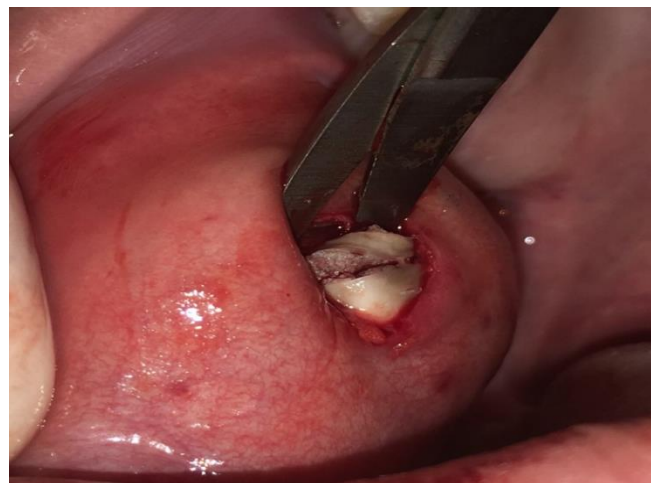

Figure 1. Sample of brownish colouration with an irregular surface and texture.

* Corresponding author. Enmanuel Parra

E-mail address: enmanuelparra_04@hotmail.com

Department of Oral Surgery, School of Dentistry, Universidad del Zulia, Venezuela

<http://doi.org/10.30485/IJSRDMS.2020.224381.1044>



The histopathological study (hematoxylin-eosin stain 400X) described a cystic cavity lined by orthokeratinized stratified squamous epithelium and a lumen partially filled orthokeratin. A fibrous connective tissue wall was also observed (Figure. 2).

A final diagnosis of EC was determined. After two years of follow-up, the patient has not shown any clinical or imaging signs of recurrence.

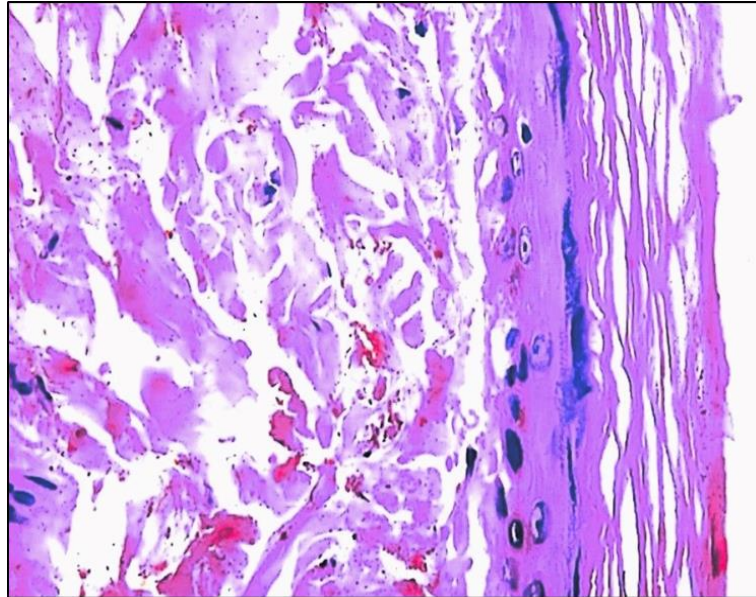

Figure 2. Photomicrograph of the histological cut (hematoxylin-eosin stain 400X). The cystic cavity lined by orthokeratinized stratified squamous epithelium and lumen partially filled by orthokeratine is observed and the fibrous connective tissue wall.

3. Discussion

EC are fluid-filled protrusions originating from the follicular infundibulum.^[2] Lesions usually occur spontaneously; however, implantation of the epithelium resulting from trauma is considered an etiologic factor, and rarely, such epidermal inclusions can develop in the mouth.^[3]

The cyst wall is lined with stratified squamous epithelium. Therefore, the peeling of keratin layers will accumulate inside the cyst. A noticeable characteristic of this pathology is that the cyst can communicate with the skin surface through a keratin-filled orifice, so-called punctum. EC may also occur due to obstruction of the follicular orifice, as seen in patients with acne vulgaris.^[2]

EC can occur in a wide age range, from 10 to 45 years of age, but most

typically arise in the third and fourth decades of life.^[4, 5] EC can be found anywhere in the body, but are most commonly seen on the face, neck, chest, upper back, scrotum, and genitals.^[6] Janarthanam and Mahadevan^[7] showed that 7% of these cysts occur in the head and neck; the oral cavity representing only 1.6%. Different studies agree that when this cyst appears in the oral cavity, the most frequent location is the floor of the mouth 1, 4, 8, 9. Other numerous areas are the lingual lateral border, lateral pharyngeal wall, the soft palate, and mandible.^[4] The most frequent intraoral locations of this entity reported in the literature at the time of this review are shown in Table 1. EC is predominantly found in males, as in our case.

Table 1. Review of the literature about the most frequent locations of EC in the maxillofacial region.

AUTHOR	YEAR	TITLE	INVESTIGATION TYPE	LOCATION	TREATMENT
Yosuke Sakamoto et al. ^[4]	2014	A case of an epidermoid cyst arising in the maxillary sinus.	Case report	Maxillary sinus	Surgical excision
Janarthanam et al. ^[7]	2012	Epidermoid cyst of the submandibular region	Case report	Floor of mouth	Surgical excision
Tanaka et al. ^[8]	2011	Large epidermoid cyst in lateral floor of mouth and submandibular region.	Case report	Floor of mouth	Surgical excision
Zeeshan et al. ^[9]	2016	Sublingual epidermoid cyst mimicking as plunging ranula – A case report.	Case report	Floor of mouth	Surgical excision

Koca et al. ^[10]	2007	Epidermoid cyst on the floor of the mouth: report of a case.	Case report	Floor of mouth	Surgical excision
Turetschek et al. ^[11]	1995	Case report: epidermoid cyst of the mouth floor: diagnostic imaging by sonography, computed tomography, and magnetic resonance imaging.	Case report	Floor of mouth	Surgical excision
Jham et al. ^[12]	2007	Epidermoid Cyst of the Floor of the Mouth: A Case Report.	Case report	Floor of mouth	Surgical excision
Da Silveira et al. ^[13]	2020	Intraoral Epidermoid Cyst With Extensive Elastofibromatous Changes: An Extremely Rare Finding.	Case report	Floor of mouth	Surgical excision
Papanayotou et al. ^[14]	1977	Epidermoid implantation cyst of the lower lip: report of a case.	Case report	Lip	Surgical excision
Phukan et al. ^[15]	2014	Cytodiagnosis of epidermoid cyst of the upper lip; A common lesion in an uncommon site.	Case report	Lip	Surgical excision
Kuroyanagi et al. ^[16]	1973	Epidermoid cyst of the upper lip: report of a case.	Case report	Lip	Surgical excision
Maranhão et al. ^[17]	2011	Atypical appearance of epidermoid cyst in tongue's ventral surface.	Case report	Tongue	Surgical excision
Gurgel et al. ^[18]	2015	Epidermoid Cyst Arising in the Buccal Mucosa: Case Report and Literature Review.	Case Report and Literature Review	Buccal Mucosa	Surgical excision
Ozan et al. ^[19]	2007	Epidermoid Cyst of the Buccal Mucosa: A Case Report.	Case Report	Buccal Mucosa	Surgical excision
Costa et al. ^[20]	2020	Epidermoid Cyst Of The Buccal Region Of The Face	Case Report	Buccal Mucosa	Surgical excision

Even though the intraoral location at the mouth level has been the most frequently documented, EC in the buccal mucosa has been poorly reported. In fact, in 2014, Gurgel et al.^[18] conducted a review regarding EC located in this area, which yielded only seven cases described in the world literature. Ozan et al.^[19] reported a case of a 38-year-old female patient with a diagnosis of EC and only mentioned two other cases of this pathology in the left buccal mucosa. In their case, the lesion's excision was done under local anesthesia, and the patient was followed up for 18 months, without showing signs of recurrence. Their approach is very similar to the one used in the present study, where no reproduction was observed after two years. CT scans play an essential role in diagnosing epidermoid cysts and determining the surgical strategy. CT usually demonstrates a well-encapsulated mass of various densities representing a mixture of fat and keratin.^[21] On ultrasound, the lesions appear round or oval, well-circumscribed, and avascular.^[2] In our case,

the tomographic study revealed an isodense, encapsulated, well-circumscribed, and unilocular lesion in the right lateral buccal mucosa. Through this imaging method, the authors established the location, size, and differential diagnoses (lipoma and salivary gland tumor) of the existing lesion and decided to practice an excisional biopsy intraorally under local anesthesia. The biopsy needs to be done to confirm the diagnosis. Histologically, an EC is lined by an epithelial cell wall. This epithelium is stratified squamous epithelium resembling the epidermis and includes a granular layer and keratin lamellae in the lumen. In contrast, "true" dermoid cysts contain skin adnexa such as hair follicles, sebaceous, and sweat glands.^[22]

There is scarce information about the immune profile of oral EC. It is reported to possess negative immunoreactivity to apoptosis-related molecules (ssDNA, cleaved Lamin A, gamma-H2AX, and cleaved caspase-3). CD138

is expressed in the squamous epithelium (mainly in the basal and spinous layers) but not in the keratinizing components.^[23] Terada^[24] and Gurgel et al.^[18] observed positive marking for the CK5/6 and CK34BE14 in the EC. Histological and immunohistochemical staining patterns differentiate epidermoid cysts from other types of cystic lesions, although the usual diagnosis for EC is based on histopathological findings. In the present case, the diagnosis was clarified with a histopathological study; Hematoxylin-eosin staining revealed the classic features of EC (cystic cavity lined by orthokeratinized stratified squamous epithelium and a lumen partially filled by orthokeratin). Even though immunohistochemistry was not necessary in the present case, it is essential to remark that this study helps clarify histopathological diagnoses for the management head and neck tumors, mainly when dealing with sarcomas and lymphomas, to establish an adequate classification and treatment.^[25] Future research on this type of cyst should be reported to contribute to recording the immunohistochemical profile of oral EC. Small uncomplicated cysts usually do not need treatment. Removal may be accomplished by simple complete surgical excision of the cyst with the cyst wall intact. A local anesthetic with epinephrine is preferred to minimize bleeding. The drug should be injected around the cyst, with avoidance of direct injection into the cyst.^[26] The complete excision should be delayed if an active infection is present as the dissection planes will be difficult. An alternative surgical approach can also be made with a punch biopsy and expulsion of the intact cyst through the small defect. If the entire cyst wall is not removed, the cyst may recur. Cysts are more challenging to remove once they have ruptured.^[27] CO₂ or erbium-YAG-laser^[2] may treat some small cysts.^[2] To preserve aesthetics, this entity's approach, if possible, must be carried out intraorally^[20], as in this case. However, occasions where the extraoral method should be practiced due to the location and size of the lesion. The low frequency of the EC in the oral cavity (and even more unusual in the buccal mucosa) exposes why this entity is rarely included among the differential clinical diagnosis of lesions in the oral cavity. We presented a very particular case of EC on the right buccal mucosa, where an excisional biopsy was performed due to the benign nature of the differential clinical diagnoses and the behavior that the lesion presented. This entity should not be ruled out of lesions that may occur in the oral cavity, even when its incidence is extremely low. During the literature review developed for our research, no similar case reported in Latin America was found.

4. Conclusion

Due to the scarcely reported cases in the literature, thinking about an epidermoid cyst in the oral cavity is unusual. Even less frequent at the level of the buccal mucosa. However, imaging studies, clinical history, and histopathology may confirm this entity's presence, and thus, as shown in our study, it should not be ruled out of the maxillofacial diagnostic repertoire.

Conflict of Interest

The authors declared that there is no conflict of interest.

Acknowledgements

This research received no specific grant from any funding agency in the public, commercial, or not-for-profit sectors.

References

- [1] Sahoo NK, Choudhary AK, Srinivas V, Tomar K. Dermoid cysts of maxillofacial region. *Med J Armed Forces India*. 2015; 71(2):S389–S394. DOI: <http://dx.doi.org/10.1016/j.mjafi.2013.11.004>.
- [2] Trung V, Thao C, Hung C, Chansomphoud V, Chansomphou V, Tinh T. Overview of epidermoid cyst. *Eur J Radiol Open*. 2019;(6):291–301. DOI: <https://doi.org/10.1016/j.ejro.2019.08.003>.
- [3] Neville B, Damm D, Allen C, Chi A. *Oral and maxillofacial pathology*: 4th ed. United States. Elsevier. 2016. Pp-32-34.
- [4] Sakamoto Y, Baba T, Kouzu Y, Koike H, Kasamatsu A, Ogawara K et al. A case of an epidermoid cyst arising in the maxillary sinus. *J Oral Maxillofac Surg Med Pathol*. 2014;(26):228–231. DOI: <http://dx.doi.org/10.1016/j.ajoms.2012.05.017>.
- [5] Zito PM, Scharf R. Cyst, Epidermoid (Sebaceous Cyst). [Internet]. United States. StatPearls Publishing. Updated 2019 Dec 25 [Rev. 2020 april]. Available from: <https://www.ncbi.nlm.nih.gov/books/NBK499974/>.
- [6] Pires-Gonçalves L, Silva C, Teixeira M, Costa-Dias S, Sousa-Mendes V. Testicular epidermoid cyst - Ultrasound and MR typical findings with macroscopy correlation. *International Braz J Urol*. 2011;37(4):534-535. DOI: <https://doi.org/10.1590/s1677-55382011000400014>.
- [7] Janarthanam J, Mahadevan S. Epidermoid cyst of submandibular region. *J Oral Maxillofac Pathol*. 2012; 16(3):435–437. DOI: <https://doi.org/10.4103/0973-029x.102511>.
- [8] Tanaka E, Matsuokab Y, Hamaguchic M, Yamamotod Y, Yonemitsue K. Large epidermoid cyst in lateral floor of mouth and submandibular region. *Asian Journal of Oral and Maxillofacial Surgery*. 2011; 23(2):99-101. DOI: 10.1016/j.ajoms.2011.01.004.
- [9] Zeeshan Q, Kashif I, Tayyaba F. Sublingual epidermoid cyst mimicking as plunging ranula – A case report. *Int J Dent Sci Res*. 2016; 3(1):22-25. DOI: <http://dx.doi.org/10.1016/j.ijdsr.2015.11.004>.
- [10] Koca H, Seckin T, Sipahi A, Kazanc A. Epidermoid cyst in the floor of the mouth: report of a case. *Quintessence Int*. 2007;38:473-7.
- [11] Turetschek K, Hospodka H, Steiner E. Case report: epidermoid cyst of the floor of the mouth: diagnostic imaging by sonography, computed tomography and magnetic resonance imaging. *Br J Radiol*. 1995;68:205-7. DOI: 10.1259/0007-1285-68-806-205.
- [12] Jham B, Duraes G, Jham A, Santos C. Epidermoid Cyst of the Floor of the Mouth: A Case Report. *Clinical Practice*. 2007; 73(6):525-528.
- [13] Da Silveira H, Lopes M, Yamamoto L, Ribeiro L, Prado K, Dias J, Esquiche J. Intraoral Epidermoid Cyst With Extensive Elastofibromatous Changes: An Extremely Rare Finding. *OOOO*. 2020;129(1):e53-e54. DOI: <https://doi.org/10.1016/j.oooo.2019.06.194>.
- [14] Papanayotou PH, Kayavis JG. Epidermoid implantation cyst of the lower lip: report of case. *J Oral Surg*. 1977 Jul;35(7):585-6.
- [15] Phukan JP, Sinha A, Pal S, Jalan S. Cytodiagnosis of epidermoid cyst of the upperlip; A common lesion in an uncommon site. *J Lab Physicians*. 2014 Jan;6(1):60-2. DOI: 10.4103/0974-2727.129097.
- [16] Kuroyanagi K, Kawabata T, Tooi M. Epidermoid cyst of upper lip: report of a case. *Bull Tokyo dent coll*. 1973 May;14(2):95-8.
- [17] Maranhão C, Freire P, Botelho T. Atypical appearance of epidermoid cyst in tongue's ventral surface. *RSBO*. 2011 Apr-Jun;8(2):240-2.
- [18] Gurgel F, Rodrigues F, Nobre F, Almeida S, Negreiros A, Socorro R, Sousa F et al. Epidermoid Cyst Arising in the Buccal Mucosa: Case Report and Literature Review. *Acta Stomatol Croat*. 2015; 49(1):65–73. DOI: 10.15644/asc48/4/8.
- [19] Ozan F, Polat HB, Ay S, Goze F. Epidermoid Cyst of the Buccal Mucosa: A Case Report. *J Contemp Dent Pract*. 2007;8(3):90-6.
- [20] Costa P, Arantes E, Campos T, Grillo M, Roma M, Benevenuto B. et al. Epidermoid Cyst Of The Buccal Region Of The Face. *OOOO*. 2020; 129(1):e101. DOI: <https://doi.org/10.1016/j.oooo.2019.06.429>.

- [21] Denison C, Ward V, Lester S, DiPiro P, Smith D, Meyer J. et al. Epidermal inclusion cysts of the breast: three lesions with calcifications. *Radiology* 1997;204(2): 493–496. DOI: 10.1148/radiology.204.2.9240542.
- [22] Dutta M, Saha J, Biswas G, Sen I, Sinha R. Epidermoid cysts in head and neck: our experiences, with review of literature. *Indian J. Otolaryngol. Head Neck Surg.* 2013; (65):14–21. DOI: 10.1007/s12070-011-0363-y.
- [23] Nakamura T. Comparative immunohistochemical analyses on the modes of cell death/keratinization in epidermal cyst, trichilemmal cyst, and pilomatricoma. *Am J Dermatopathol.* 2011 Feb;33(1):78-83. DOI: 10.1097/DAD.0b013e3181e3aec1.
- [24] Terada T. Squamous cell carcinoma originated from an epidermal cyst. *Int J Clin Exp Pathol.* 2012;5(5):479-81.
- [25] Caly D, Viana A, Rapoport A, Dedivitis R, Curioni O, Cernea C, Brandão L. Indications and pitfalls of immunohistochemistry in head and neck cancer. *Braz J Otorhinolaryngol.* 2013;79(1):75-81. DOI: 10.5935/1808-8694.20130013.
- [26] Bin Manie M, Al-Qahtani K, Al Ammar A, Islam T, Otaibi F. Epidermoid cyst of the suprasternal region: a rare case report. *Braz. J. Otorhinolaryngol.* 2020; 86(1): 133-135. DOI: 10.1016/j.bjorl.2016.04.010.
- [27] Sempowski I. Sebaceous cysts. Ten tips for easier excision. *Can Fam Physician.* 2006;52(3):315–317.

How to cite this Article: Bustamante G, Cedeño A, Perez L, Parra E, Angulo C. Epidermoid Cyst in an Unusual Location: A Case Report. *International Journal of Scientific Research in Dental and Medical Sciences*, 2020;2(3):92-96. doi:10.30485/IJSRDMS.2020.224381.1044.